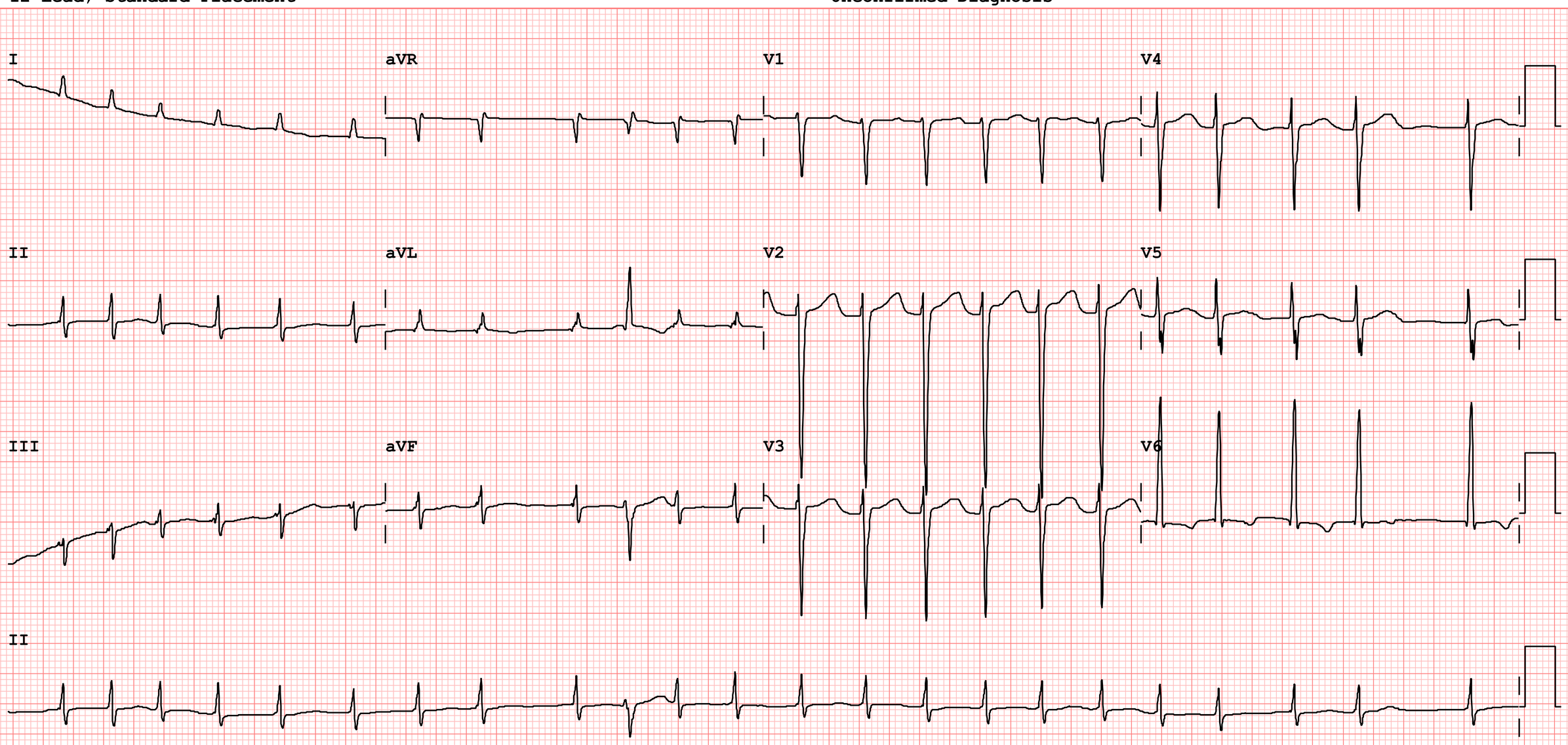
BUDIGONDA ILAIAH 12/10/2021 16:35:28

60 Years Male SRINIVASA HEART CENTRE,HNK,WGL.

Rate	139	. ATRIAL FIBRILLATION.....V-rate 81-161, irreg A-activity
RR	432	. VENTRICULAR PREMATURE COMPLEX.....V complex w/ short R-R interval
PR		. CONSIDER LEFT VENTRICULAR HYPERTROPHY.....(S V1/V2+R V5/V6) >3.50mV
QRSD	78	. NONSPECIFIC T ABNORMALITIES, LATERAL LEADS.....T <-0.10mV, I aVL V5 V6
QT	319	. BORDERLINE PROLONGED QT INTERVAL.....QTc >475mS
QTcB	485	
QTcF	422	
--AXIS--		
P		
QRS	-2	
T	115	

- ABNORMAL ECG -

12 Lead; Standard Placement Unconfirmed Diagnosis



Device: Speed: 25 mm/sec Limb: 10 mm/mV Chest: 10.0 mm/mV F 60~ 0.15-150 Hz 100B CL P?